

A newborn baby is lying on a blue hospital bed, wearing a pink long-sleeved shirt and pants. The baby has a white bandage on their right wrist and a small orange tag. Medical equipment, including a clear plastic container with wires and a white paper with a circular logo, is visible in the background. The text "ONE SUPPORT ONE LIFE" is overlaid diagonally across the image.

ONE SUPPORT ONE LIFE



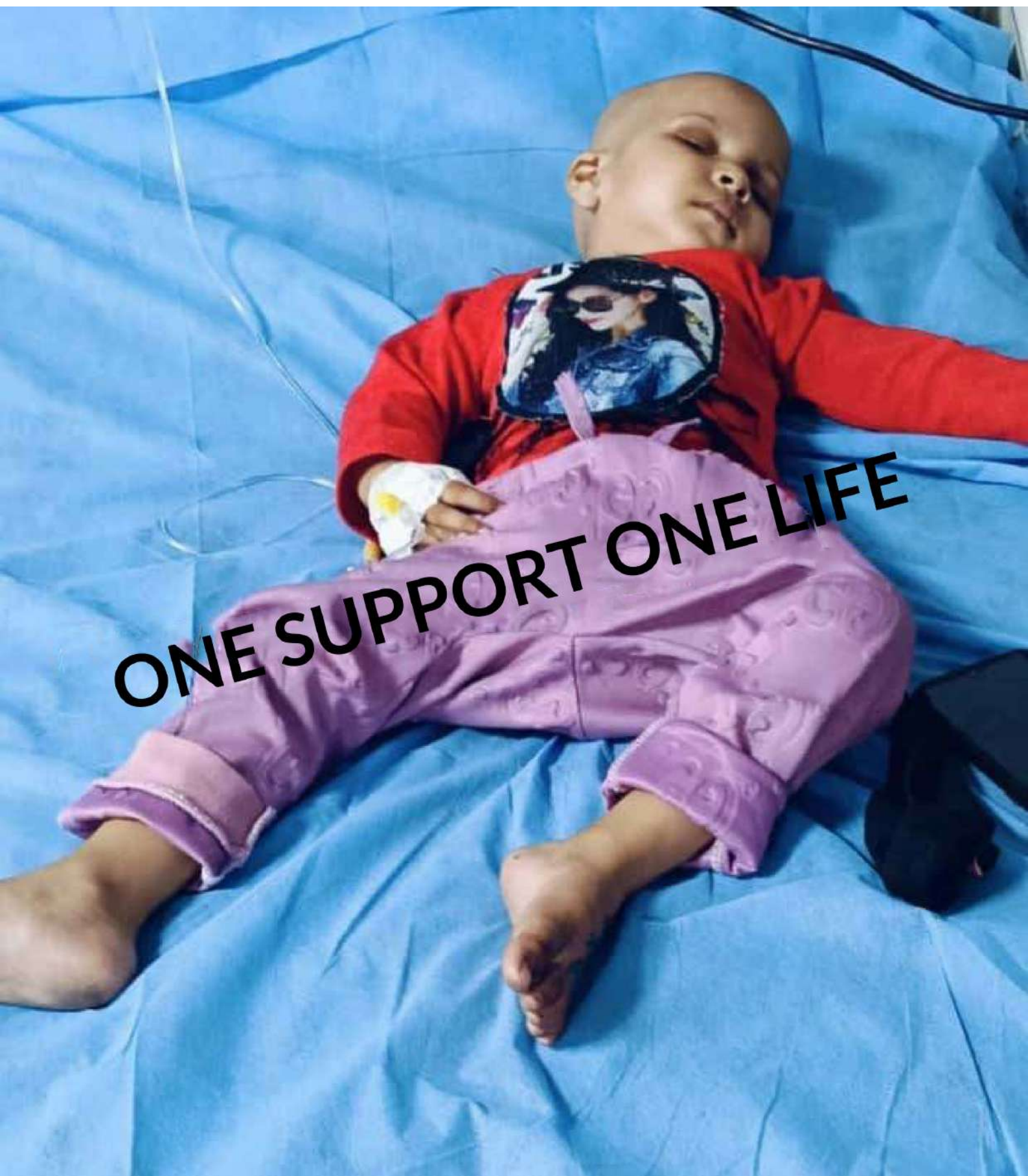

ONE SUPPORT ONE LIFE

29/03/25.

② EORB post upfront Enucleation
prob on ARET Cycle 2
D 7 16 day

clinically well

3.7 > $\frac{0.93}{0.33}$ < 1.72 (L)

LE7/KFT - (N)

Adm:

- Inj. VINCRIStINE

3.5 mg i.v SLOW PUSH
on 29/03/25
05/04/25

- Inj. G-CSF 50 mg s/c

2 24 H x 2 days

on 29/03/25
30/03/25

- N/V on 05/04/25

E CBL/LE7/KFT

ONE SUPPORT ONE LIFE



Dr. MANASEE DEKA
Senior Resident
D.M. Pediatric Oncology
AIIMS, New Delhi-110029

बाल विकास विभाग



UHID 107923887

ABHA:

mahichaureya23@ssdm

Depl No: 20250030000381

MAHI CHAURASYA

कमरा / Room

C-211

Queue /

संख्या

F18

Unit-III Paediatric

ONE SUPPORT ONE LIFE

(17)

9.4.25

N/V on 05/04/25 i CBC/C

KH

Memorandum



अ० भा० आ० सं० अस्पताल / A.I.I.M.S. HOSPITAL
नहिरंग रोही विभाग / Out Patient Department



आम विभाग विभाग
UNID. 107923887



Dept No: 2075020000361

MAHI CHAURASIA MAH

D/O BUREEV

27/11/2024 / नहिरंग

DR. SANT RABIR NAGAL - LIVER

कमरा / Room

C211

Queue /

संख्या

N11

UNV-HI, Paediatric

OPR-6

अनुमति संकेत नं./O.P.D. Regn. No.

शुक्र

ONE SUPPORT ONE LIFE

रिपोर्ट / Diagnosis

Eye - Retinitis - up front ophthalmia

दिनांक / Date

उपचार / Treatment

HAPO

intraocular deposits

11/5

27m old girl's parents

40 reduction of eye
white reflex } August 2024

Evaluated in RPE - Since Nov 2023

Eye - Leukocoria

Eye - white exudate

Anterior uveitis with
characteristic

Sto Heterogeneous intraocular
masses with high spikes
Sto calcification stones

Amx - MRL

re completely filled with 72-hypopyon

masses - heterogeneous intraocular hemorrhage



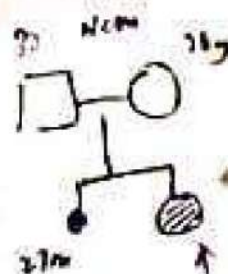

Am - 0
normal - USG
PCTP

As wt - 3kg

NIU - Day 0

normal jaundice
at day 17



CLEAN AND GREEN AIIMS / एक साफ और स्वच्छ, स्वच्छता में आज का दिन

अपदान जीवन का बहुमूल्य उपहार / ORGAN DONATION - A GIFT OF LIFE

O.R.B.O., AIIMS, 26383360, 26503464, www.orbo.org Helpline - 1060 (24 hrs service)



metropolitan.nhp.gov.in

DoD 17083



अ० भा० आ० सं० अस्पताल / A.I.I.M.S. HOSPITAL बहिरंग रोगी विभाग / Out Patient Department

गमनागमन के लिए अस्पताल के अंदर प्रवेश करना वर्जित है / Entry/Exit is PROHIBITED IN HOSPITAL PREMIS

LX15012500921

रोगी विभाग / UHID 107823887



Dep. No. 2025003000000000

Mahesh Choudhary

कक्षा / Room C-211

Queue / अंश F22

Unit III Paediatric

LC1501251440

107823887



रोगी विभाग / O.P.D. Reg.

ONE SUPPORT ONE LIFE

08/25/1357
15/125

रिपोर्ट / Diagnosis

दिनांक / Date

उपचार / Treatment

7

10. K

(R) EORB / upfront enucleation

HPE - sclerotic invasion
extensive desmoplastic
massive choroidal invasion

BMA + BMBx
CSF

done 0.14/1/25

Adv -> To meet Dr. Chivers - for
clero plan.

RT Plan

LFT / LFT-P

Adv RT 40Gy
+ post op had

10.1 } $\frac{10510}{3850}$ (3634/10)

Dr. Amit
DM Resident
Pediatric Oncology
DMC - 52671
AIIMS - New Delhi

flw on 20/1/24

Adv: Right EORB / upfront Enucleation

10.10 } $\frac{10510}{3850}$ (3.63)

- B/L BMA + BMBx } To discuss in
CSF (14/1)

RT/LFT: NNL

- PET to discuss in PET conference

HB Ag / Anti HBS: 0.3/1.0

- ARET Protocol from daycare

Anti HCV: 0.04



CLEAN AND GREEN AIIMS / एक ही छत के अंतर्गत स्वास्थ्य सेवाएं
अंगदान - जीवन का बहुमूल्य उपहार / ORGAN DONATION - A GIFT OF LIFE
O.R.B.O. AIIMS 26562362, 26593444, www.orbo.org Helpline - 1090 (24 hrs service)



15/3/25

(R) GORB / m ARGST protocol

upfront enucleation

CBC
(15/3/25)

Received $\neq$ 1 cycle

10/2/25 to 10/5/25

10.10
3470
454 x 10³
1340

CERT detected on registration done

no fresh issue

ONE SUPPORT ONE LIFE

planned ARGST protocol x 4 cycles

Done for 2nd cycle, dated 21/3/25

gtx

Adv:

- INT VINCRISTINE 0.35 mg w slow push (D7, D11)
- INT CYCLOPHOSPHAMIDE 440 mg in 100ml NS over 60 mins (D1, D2)
- INJ MESNAT 150 mg at 0, 3 $\rightarrow$ 6 hrs & cpm (D1, D2)
- INT ETOPOSIDE 30 mg in 100 ml NS over 60 mins (D1, D2)
- INJ CHEPLATIN 25 mg in 50ml NS over 6 hrs (D1, D2)
- INJ G-CSF 50 mg s/c OD x 5 days 20/3 21/3 22/3
- INJ EMECER 1.5 mg w stat
- INJ DOXA 1.5 mg w stat
- to conti SCORPAN
- sup EMECER (92mg) 3ml o-o-o x 3 days
- W 29/3/25 16 Amm

8/3/2025

1050

5240

380 x 10³

1730

LG/KCT (v)

Q EORR / on ARGT protocol

1st cycle received 10/2/25 to 12/2/25

no fresh urine

due for DM / cycle 2

QW

Q W VINCERINIC 0.45 mg W slow push 10/3/25 ✓ 11/3/25

to cont SCPTAN (5/40) and A/D

Next chemo date to be taken for 18/3/25
(to 23/3/25)

Next visit - 15/3/2025

ONE SUPPORT ONE LIFE

QW 1



अ० भा० आ० सं० अस्पताल / A.I.I.M.S. HOSPITAL
बहिरंग रोगी विभाग / Out Patient Department



अस्पताल में धूम्रपान मना है / SMOKING IS PROHIBITED IN HOSPITAL PREMISES

अस्पताल में

रोगी विभाग

UNID 107923887

रोगी / Un

रोगी / De



ADHA

mailto:maurichaurasiya@aiims.edu

Dept No. 202500000381

MAHI CHAURASIYA

कक्षा / Room

C-311

Queue /

बैठक

F20

Unit / Bed No.

OPR-6

ONE SUPPORT ONE LIFE

विभाग / Diagnosis

(R) EORL

LC13823504244 107923887



MAHI CHAURASIYA

दिनांक / Date

उपचार / Treatment

9-15

9-15

LC1382350493 107923887

MAHI CHAURASIYA

• CBC, LFT, KFT (14/3/25)

• W 15/3/25

LC28837501433 107923887



LC2883750287 107923887



MAHI CHAURASIYA

रोगी विभाग

UNID 107923887



ADHA

mailto:maurichaurasiya@aiims.edu

Dept No. 202500000381

MAHI CHAURASIYA

कक्षा / Room

C-211

Queue /

बैठक

F8

Unit-III Pediatric

डॉ. सुग्रीव

3rd Floor - P-1000

DIST. SANT KABIR NAGAR, UTTAR

PRADESH INDIA

PH. 0021033147

Follow Up Patient

General R & D



Reporting: 04/02/17

14-02-2025

LC28837502261 107923887



LC28837501390 107923887



MAHI CHAURASIYA

9-15

ADH

• CBC, LFT, KFT

• Next visit → 29/5/25

माहि चौरासीया



डॉ. जगदीश प्रसाद मोहन
Dr. Jagdish Prasad Mohan

Unit-III Pediatric

Unit-III Pediatric

Unit-III Pediatric

Unit-III Pediatric

Unit-III Pediatric

Unit-III Pediatric

Unit-III Pediatric

Unit-III Pediatric

Unit-III Pediatric

Unit-III Pediatric

Unit-III Pediatric

Unit-III Pediatric

CLEAN AND GREEN AIIMS / स्वच्छता का सर्वोच्च मानक, अस्पताल में धूम्रपान मना है

अंगदान जीवन का बहुमूल्य उपहार / ORGAN DONATION - A GIFT OF LIFE

O.R.B.O. AIIMS, 26588360, 26593444, www.orbo.org Helpline - 1060 (24 hrs service)



3/3/25

C10 - (K) EORRB / upfront enucleation / stage III.

CBC →
9.9 → 5740
1960 2.82

no complaints.

→ not received P7/D14

incubate

ONE SUPPORT ONE LIFE

→ with note

RS . RS = BS dea

CNS : 115 2 heard

PA : after

CNS : 4 CS 15/13

Ad u

→ IV incubine 0.3mg slow
from 3/3/25

→ fu on 8/3/25
= CBC / KFT / CFT

→ 100% reg

Dr. Rema J. Pedroni

- Chemo date from daycare. (to be given @ 75% 4v of SAM)
- HIV $\frac{I}{II}$ - Tptate no. 2.
- BERA - ^(1st) 6th floor RAK OPD.
- POC file date.
- N/V in OPD on 18/01/2015 @ 2:00 PM/15.

Shivani

Chemo date: _____

24/1 - d₀
25/1 - d₁
26/1 - d₂

[illegible]

ONE SUPPORT ONE LIFE

① LO RLS → info select much
at NPE

Ecto: To do

- 106 file date → 20/1/25
- no active complaints

no active components

Metastatic w/ up

- BSA - no mets
- CSF - Ovarian
- PET - no mets
- AMBU - pending
- Baseline BSA pending

Lympho mononuclear cells

URN-250129171 1879238-7



Rohit Chaurasia

$44 \mid 44 - 2$
 $114 - NR$
 $11.5 \rightarrow \frac{12,490}{3840} \leftarrow 4.32$

URN-250125171 1879230-7
Rahichauranya

chemo → dated 24/- 26/1 for DayCare.
RT registration → 20/1/25
4# RT to be given N/o 20/1/25 @ 2pm in MC clinic after 4# of ARET.
Dineen.

Lab 7 Linear
CRP

Senior Research
Dietary Oncology
Unit
University of Cambridge



अ० भा० आ० सं० अस्पताल / A.I.I.M.S. HOSPITAL
बहिरंग रोगी विभाग / Out Patient Department
अस्पताल में शराब पीना वर्जित है / SMOKING IS PROHIBITED IN HOSPITAL PREMISES



बहिरंग रोगी विभाग
UHO: 107923887
MHA
mahichaureya31@gmail.com
Dept No: 20250230000895
Mahi Chaurasiya

कमरा / Room
C-217
Queue / संख्या
N3
Unit: PCSC PAEDS

LN19022501117 107923887

LN1902251572 107923887
MahiChaurasiya

D/O SUGREY
34 YM 28D / P/182cm
DST SANT KABIR NAGAR UTTAR
PRADESH INDIA

Reporting: 01 38 02
04/01/2025

ONE SUPPORT ONE LIFE

रिपोर्ट / Diagnosis

उपचार / Treatment

Do (R) EORB

(12)

क

Re discussion → (Pre op MRI) → ON nerve (N)

Child is a Do (R) eye RB → up front enucleation on 14/12/24
(NPE) → massive choroidal invasion
scleral invasion along with extraocular
deposits
ON → dist end is free of tumor

metastatic workup:

child will be EORB as scleral
invasion along with
extra scleral
deposit

PET scan → 11/2/6/25 → to expedite

CSF
B/L BMA + BMA → 11/10/2025

Rt registration done on → 20/1/2025

wireless numbers → NR



Doc

WFA/ARBO

CLEAN AND GREEN AIIMS / एक साफ और हरियाली, स्वास्थ्य में देना है
अंगदान जीवन / ORGAN DONATION - A GIFT OF LIFE
AIIMS, 26500304, 26593444, www.orbo.org Helpline - 1960 (24 hrs service)



8/3/2025

1050
5240
380 x 10³
1730

LG/KCT (v)

Q EORR / on ARGV protocol

1st cycle received 10/2/25 to 12/2/25

no fresh urine

due for DM / cycle 1

QW

Q W VINCERINIC 0.45 mg W show peak 10/3/25 11/2/25

to cont SCPRAN (5/40) send A/D

Next chemo date to be taken for 10/3/25

Next visit - 15/3/2025 (to 23/3/25) SCPR

ONE SUPPORT ONE LIFE

QW



अ० मा० आ० सं० अस्पताल / A.I.I.M.S. HOSPITAL
बहिरंग रोगी विभाग / Out Patient Department



आरोग्य विभाग

UHLID 107823887



Dept No. 20200000000000000000

Male Chaudhary

Room

C 211

Queue

F25

Unit II. Paediatric

OPR-6

ONE SUPPORT ONE LIFE

रिक्त/Diagnosis

① cataract

रिक्त/Date

उपचार/Treatment

7

10/1/25

RE discussion - on read (R)
no scleral brush seen

but. HPE 40 x scleral union, along i. endothelial
deposits.

cat
BMA + BMR

done due to 14/1/25

no active complaints.

10x file date on 20/1/25

Ant nbk = 2



CLEAN AND GREEN AIIMS / एम्स का हरी गुरुकुल, स्वच्छता है शक्ति का
अंगदान जीवन का बहुमूल्य उपहार / ORGAN DONATION - A GIFT OF LIFE
O.R.B.O., AIIMS. 265883460 265893444, www.orbo.org Helpline - 1060 (24 hrs service)



reaching up to 1000

CN - does not seem to be involved

71. 2013 - isentropic

(2) eye - wnc.

(2) eye = WNL.
Seagull EVA - normal behind primary body forming lens i (lens).

ber $\begin{cases} \text{asab} \\ \text{g rpu} \end{cases}$

not follow:

Carroll

ONE SUPPORT ONE LIFE

endometrium @ age 40 - 45 is primary important on 19/12/12

note - poorly differentiated Rb E neurons and

Calupfation

- massive choroidal invasion present

- minor choroidal invasion present
- Subretinal invasion along i. intracanal deposits

- CN - cut end is free of tension

- ON - cut end in 0.1m
- 1200 700m pathologist singing 1734 No m.

OIE - about 1/2 inch
- out at - ①

• rotab. ②

not -

$\mu_{\text{H}} = 81 \text{ mm}$

• $25/25/100 = 2500$
• 2500

11 am,

plw m. 21m Sri

MCB Any Case -

Now, $\frac{MCO_2 \text{ Any time}}{CSF + A/L \text{ BM} + B_2} = 10/01/25$

- PET. CT form ✓

MRI RE discussion

referred to
14/1/75
- RC - 24

- RC - aluminum

CPSC/ 67/ 117

1163Ag (anti-1160/anti-116

61114 - July 1 - 1070 cm⁻¹

9/1/2025 (Thursday)

~~PSC class 2/100~~